doi 10.30491/IJMR.2023.410965.1264



## **Oral Considerations in Inflammatory Bowel Disease**

## Sajad Ahmad Buch 1\*

<sup>1</sup> School of Dentistry, International Medical University, Kuala Lumpur-Malaysia

\* **Corresponding Author:** Sajad Ahmad Buch, School of Dentistry, International Medical University, No. 126, Jalan Jalil Perkasa 19, Bukit Jalil-57000, Kuala Lumpur-Malaysia. E-mail: buchh.sajad@gmail.com

Received August 10, 2023; Accepted August 12, 2023; Online Published September 6, 2023

## **Dear Editor**

Extra-intestinal signs of inflammatory bowel disease (IBD) can reach a site as far as oral cavity. The oral cavity manifestations of IBDs are many and more likely missed by the general practitioners and gastroenterologists. IBD comprises of many chronic states occurring at different locations along the digestive system.<sup>1</sup> The two most important conditions under the umbrella term IBD are ulcerative colitis (UC) and crohn's disease (CD). Both the conditions are associated with chronic inflammation but can lead to acute flare ups. CD occurs anywhere along the digestive tract but mostly affects small intestine, whereas UC exclusively occurs in the large intestine.<sup>2</sup> IBD is considered as a multifaceted disorder with involvement of genetics, immune system, and environmental factors. IBD in addition to the anticipated gastrointestinal signs may have extra-intestinal manifestations in the range of 6% to 47%.<sup>3</sup> IBD manifests with diarrhoea, abdominal pain, weight loss, blood in stools, and production of cytokines, free radicals and proteolytic enzymes that cause inflammation and ulcerations.<sup>4,5</sup>

The most common extra-intestinal sites affected in

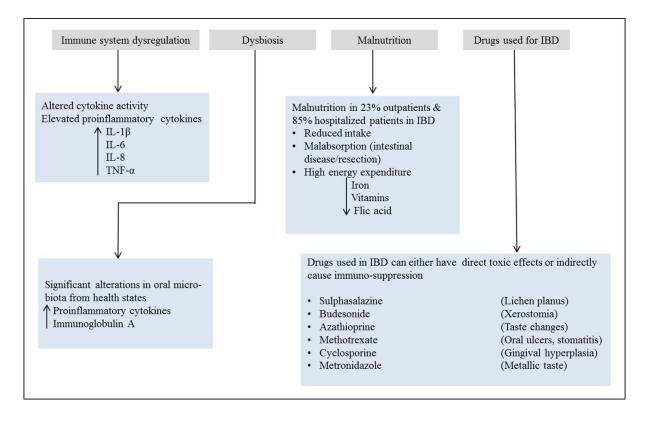

**Copyright** © 2023 The Author(s). This is an open-access article distributed under the terms of the Creative Commons Attribution License (http:// creativecommons.org/licenses/by/4.0), which permits unrestricted use, distribution, and reproduction in any medium, provided the original work is properly cited.

IBD are skin, biliary tract, eyes and joints.<sup>6-9</sup> IBD can manifest in oral cavity also and sometimes the signs appear in mouth even before the disease manifests in the intestines.<sup>10</sup> It is important to recognize and refer such cases for timely diagnosis of IBD and necessary treatments. It is reported that oral manifestations can occur in 5% to 50% of IBD patients.<sup>11</sup> The IBD's extra-intestinal lesions of oral cavity are seen more in CD than in UC and are in the form of both the specific and the non-specific lesions (Table 1).<sup>3</sup>

Specific oral lesions	Non-specific oral lesions
Indurated tag like lesions	Apthous stomatitis
Cobblestoning	Pyostomatitis vegetans
Mucogingivitis	

Irrespective of being specific or non-specific, these lesions in the oral cavity may also occur due to malnutrition,<sup>12</sup> but also due to the drugs used to treat IBD.<sup>13</sup> The pathogenesis of oral lesions in IBD is illustrated in (Figure 1).<sup>14</sup>

The treatment of underlying IBD is very important and lays the foundation for treatment of any extraintestinal lesions, like in oral cavity.<sup>15</sup> The oral lesions secondary to IBD will often resolve after the primary gastrointestinal disease is treated with medications which may include drugs targeting inflammation, heightened immune system, as well as some biological drugs.<sup>16-18</sup>

## References

- Galbraith SS, Drolet BA, Kugathasan S, Paller AS, Esterly NB. Asymptomatic inflammatory bowel disease presenting with mucocutaneous findings. Pediatrics. 2005;116(3):e439-44. doi:10.1542/peds.2004-2281
- 2. Baumgart DC, Sandborn WJ. Crohn's disease. The Lancet. 2012; 380(9853):1590-605. doi:10.1016/S0140-6736(12)60026-9

- 3. Lankarani KB, Sivandzadeh GR, Hassanpour S. Oral manifestation in inflammatory bowel disease: a review. World J Gastroenterol. 2013;19(46):8571-9. doi:10.3748/wjg. v19.i46.8571
- Szigethy E, McLafferty L, Goyal A. Inflammatory Bowel Disease. Child Adolesc Psychiatr Clin N Am. 2010;9(2):301-8. doi:10.1016/j.chc.2010.01.007
- Stokkers PC, Hommes DW. New cytokine therapeutics for inflammatory bowel disease. Cytokine. 2004;28(4-5):167-73. doi:10.1016/j.cyto.2004.07.012
- Barrie A, Regueiro M. Biologic therapy in the management of extraintestinal manifestations of inflammatory bowel disease. Inflamm Bowel Dis. 2007;13(11):1424-9. doi:10.1002/ibd. 20196
- Levine JS, Burakoff R. Extraintestinal manifestations of inflammatory bowel disease. Gastroenterol Hepatol. 2011; 7(4):235-41.
- Huang BL, Chandra S, Shih DQ. Skin manifestations of inflammatory bowel disease. Front Physiol. 2012;3:13. doi:10.3389/fphys.2012.00013
- Dorofeyev AE, Vasilenko IV, Rassokhina OA. Joint extraintestinal manifestations in ulcerative colitis. Dig Dis. 2009;27(4):502-10. doi:10.1159/000233289
- 10. William T, Marsch WC, Schmidt F, Kreft B. Early oral presentation of Crohn's disease. J Dtsch Dermatol Ges. 2007;5(8):678-9. doi:10.1111/j.1610-0387.2007.06429.x
- 11. Colella G, Riegler G, Lanza A, Tartaro GP, Russo MI, Tartaglione M. Changes in the mouth mucosa in patients with chronic inflammatory intestinal diseases. Minerva Stomatol. 1999;48(9):367-71.
- Muhvić-Urek M, Tomac-Stojmenović M, Mijandru ić-Sinčić B. Oral pathology in inflammatory bowel disease. World J Gastroenterol. 2016;22(25):5655-67. doi:10.3748/wjg.v22.i2 5.5655
- Lauritano D, Boccalari E, Di Stasio D, Della Vella F, Carinci F, Lucchese A, et al. Prevalence of oral lesions and correlation with intestinal symptoms of inflammatory bowel disease: a systematic review. Diagnostics. 2019;9(3):77. doi:10.3390/ diagnostics9030077
- Sbeit W, Kadah A, Mahamid M, Karayanni H, Mari A, Tali S, et al. Oral manifestations of inflammatory bowel disease: the neglected piece of the puzzle. Eur J Gastroenterol Hepatol. 2020;32(11):1422-31. doi:10.1097/MEG.0000000000001918
- 15. Daley TD, Armstrong JE. Oral manifestations of gastrointestinal diseases. Can J Gastroenterol Hepatol. 2007;21:952673. doi:10.1155/2007/952673
- Rowland M, Fleming P, Bourke B. Looking in the mouth for Crohn's disease. Inflamm Bowel Dis. 2010;16(2):332-7. doi:10.1002/ibd.20983
- Zbar AP, Ben-Horin S, Beer-Gabel M, Eliakim R. Oral Crohn's disease: is it a separable disease from orofacial granulomatosis? A review. J Crohns Colitis. 2012;6(2):135-42. doi:10.1016/ j.crohns.2011.07.001
- 18. Boirivant M, Cossu A. Inflammatory bowel disease. Oral Dis. 2012;18(1):1-15. doi:10.1111/j.1601-0825.2011.01811.x